Tasks for students of International faculty, specialty of "Dentistry" on module №1 "The locomotor system"

Topic. Craniology. Morfofunctional anatomy of the skull. Bones of the skull: frontal, parietal, occipital. The structure, malformations.

1. A casualty has a trauma of soft tissues and parietal bones in the place of synostosis accompanied by profuse bleeding. What vessel formation has been 'Injured?

- A. Sinus sagittalis superior
- B. Sinus transversus
- C. Sinus petrosus superior
- D. Sinus rectus
- E. Sinus sagittalis inferior

A. Sinus sagittalis superior

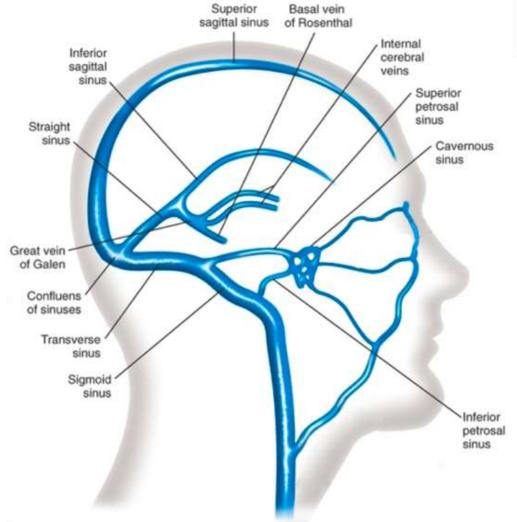

-1